Geosmithia argillacea: An Emerging Cause of Invasive Mycosis in Human Chronic Granulomatous Disease

Suk See De Ravin,¹ Malliswari Challipalli,² Victoria Anderson,³ Yvonne R. Shea,⁴ Beatriz Marciano,³ Dianne Hilligoss,¹ Martha Marquesen,¹ Rosamma DeCastro,¹ Yen-chun Liu,⁵ Deanna A. Sutton,⁶ Brian L. Wickes,⁶ Patricia L. Kammeyer,² Lynne Sigler,⁷ Kathleen Sullivan,⁸ Elizabeth M. Kang,¹ Harry L. Malech,¹ Steven M. Holland,³ and Adrian M. Zelazny⁴

¹Laboratory of Host Defense and ³Laboratory of Clinical Infectious Diseases, National Institutes of Allergy and Infectious Diseases, ⁴Microbiology Service, Department of Laboratory Medicine, Clinical Center, and ⁵Laboratory of Pathology, National Cancer Institute, National Institutes of Health, Bethesda, Maryland; ²Departments of Pediatrics and Pathology, Loyola University, Maywood, Illinois; ⁶Department of Pathology, Department of Microbiology and Immunology, University of Texas Health Science Center, San Antonio, San Antonio, Texas; ⁸Division of Allergy and Immunology, Children's Hospital of Philadelphia, Philadelphia, Pennsylvania; and ⁷University of Alberta Microfungus Collection and Herbarium, Edmonton, Alberta, Canada

Background. Chronic granulomatous disease (CGD) is an inherited disorder of the nicotinamide adenine dinucleotide phosphate oxidase that leads to defective production of microbicidal superoxide and other oxidative radicals, resulting in increased susceptibility to invasive infections, especially those due to fungi.

Methods. Geosmithia argillacea was identified from cultured isolates by genomic sequencing of the internal transcribed spacer region. Isolates previously identified as *Paecilomyces variotii*, a filamentous fungus closely resembling *G. argillacea*, were also examined.

Results. We identified *G. argillacea* as the cause of invasive mycosis in 7 CGD patients. In 5 cases, the fungus had been previously identified morphologically as *P. variotii*. All patients had pulmonary lesions; 1 had disseminated lesions following inhalational pneumonia. Infections involved the chest wall and contiguous ribs in 2 patients and disseminated to the brain in 1 patient. Four patients with pneumonia underwent surgical intervention. All patients responded poorly to medical treatment, and 3 died.

Conclusions. We report the first cases of invasive mycosis caused by *G. argillacea* in CGD patients. *G. argillacea* infections in CGD are often refractory and severe with a high fatality rate. Surgical intervention has been effective in some cases. *G. argillacea* is a previously underappreciated and frequently misidentified pathogen in CGD that should be excluded when *P. variotii* is identified morphologically.

Chronic granulomatous disease (CGD) is a rare inherited disorder involving defective nicotinamide adenine dinucleotide phosphate oxidase function, which leads to defective production of antimicrobial superoxide anion and related oxygen intermediates critical for host defense [1]. Clinically, CGD patients develop recurrent life-threatening infections and extensive tissue granuloma formation, autoimmune diseases, and

Clinical Infectious Diseases 2011;52(6):e136-e143

Published by Oxford University Press on behalf of the Infectious Diseases Society of America 2011. 1058-4838/2011/526-0001\$37.00 DOI: 10.1093/cid/ciq250 inflammatory bowel disease, which may require immunosuppressive or immunomodulatory therapy. The pathogens that commonly cause infection in CGD include the bacteria *Staphylococcus aureus, Serratia marcescens, Burkholderia cepacia* complex, and *Nocardia* species and the fungi *Aspergillus* species, especially *Aspergillus fumigatus* and *Aspergillus nidulans* [2]. Other less common fungi, such as *Paecilomyces* species and *Trichosporon inkin*, are encountered more frequently in patients with CGD than among the general population, highlighting the fact that patients with CGD have a unique susceptibility pattern [1].

New pathogens are continually being identified as a result of improvements in microbiologic culture and identification techniques. The use of genomic sequencing and the increasing number of sequences available in databases have permitted identification

Received 28 September 2010; accepted 13 December 2010.

Correspondence: Suk See De Ravin, MD, Laboratory of Host Defense, National Institutes of Allergy and Infectious Diseases, NIH, 10 Center Dr, 5W-3816, Bethesda, MD (sderavin@niaid.nih.gov).

of emerging pathogens (eg, *Granulibacter bethesdensis*) [3] in CGD patients, as well as the reassignment of misidentified pathogens (eg, *Neosartorya udagawae*) [4, 5] to their correct taxa.

Here we describe, to our knowledge, the first report of invasive mycoses caused by another emerging pathogen, *Geosmithia argillacea*, in 7 CGD patients. This disease was aggressive, involving invasion across tissue planes or metastatic dissemination in 3 patients. As shown by genomic sequencing of stored fungal isolates, isolates from 4 of these patients had been misidentified originally as *Paecilomyces variotii*, which resembles *G. argillacea* morphologically. Correct identification has important therapeutic and prognostic implications.

Materials and Methods

Isolates

We reviewed microbiology data of isolates identified as G. argillacea or P. variotii from all CGD patients (Institutional Board Approved protocol 05-I-0123, 93I-0119) obtained since 2000. Twenty-three isolates that were obtained from sterile biopsy sites or were repeat isolates were subjected to molecular sequencing to confirm their species identification. Isolates from cases 1 and 4 were grown and identified at another institution, and the isolate from case 7 was referred to the National Institutes of Health for identification. Selected isolates for each patient were kept in 2-mL sterile water vials at room temperature or lyophilized. Morphology was assessed macroscopically and microscopically from Sabouraud plates incubated at 28°C and/or Sabouraud and potato dextrose agar (PDA) slide cultures using lactophenol aniline blue preparations. Isolates from cases 2, 4, 6 and 7 have been deposited at the University of Alberta Microfungus Collection and Herbarium (as UAMH 10595, UAMH 9833, UAMH 10758, and UAMH 10905, respectively.

Molecular Identification

Mycelial DNA was extracted with the UltraClean Microbial DNA Isolation kit (MoBio Laboratories) according to the manufacturer's instructions for molds and quantified with a spectrophotometer (NanoDrop). The internal transcribed spacer (ITS) region was amplified using published primers ITS1 and ITS4 [6] using Ready to Go Beads (GE Healthcare) in a PTC-200 Thermal Cycler (MJ Research) with the following cycling parameters: 1 cycle of 95°C for 5 min, then 34 cycles of 60 seconds at 95°C, 60 seconds at 55°C, and 60 seconds at 72°C, followed by 10 min at 72°C.

Polymerase chain reaction (PCR) amplicons were purified with the Microcon YM-100 centrifugation filter device (Millipore) and sequenced on a 3100 sequencer (Applied Biosystems) using the same PCR primers. Results were analyzed using Lasergene software, version 7.0 (DNASTAR). Sequences were compared with GenBank sequences by means of nucleotidenucleotide Basic Local Alignment Search Tool (BLASTn) and aligned to best-matched sequences by means of CLUSTAL W using MegAlign (DNASTAR). Phylogenetic trees were constructed using the Phylip 3.60 package [7]. Distance matrices based on the Kimura 2-parameter model were produced with the DNADIST program, and a neighbor-joining tree constructed with the NEIGHBOR program. Bootstrapping was performed using SEQBOOT (100 iterations).

An isolate from case 4 could not be regrown from the stored culture stock for sequence-based identification. Direct amplification and sequencing of the ITS region was performed on DNA isolated directly from the culture stock, producing a match for *G. argillacea*. Because this sequence was shorter than those of the other 6 isolates, it was not included in the phylogenetic analysis.

Antifungal Susceptibility Testing

Antifungal drug susceptibility testing was performed by means of broth microdilution at the Fungus Testing Laboratory, University of Texas Health Sciences Center, using the

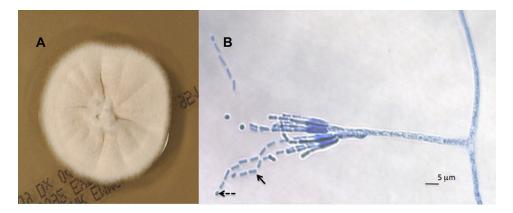

Figure 1. A, Macroscopic morphology of *Geosmithia argillacea* on Sabouraud dextrose agar after 7 days at 28°C. B, Microscopic morphology of *G. argillacea* showing asymmetric biverticillate penicillus and cylindrical (*solid arrow*) to more mature ovoid shaped (*dotted arrow*) conidia.

Clinical Laboratory Standards Institute (CLSI) M38-A2 method [8].

RESULTS

Morphological Characteristics

Colonies on Sabouraud agar plates grew relatively slowly and appeared as cream to pale brown–colored powdery molds, with colonies reaching a diameter of 3 cm in 1 week at 28°C (Figure 1A). All isolates were thermophilic, displaying good growth at 42°C. Microscopic examination of the cultures revealed hyaline, rough septate conidiophores bearing monoverticillate, biverticillate, or terverticillate penicilli. Phialides were cylindrical with a tapering tip producing smooth-walled cylindrical or box-shaped conidia measuring 3.0–4.5 by 1.5–2.7 μ m, which later appeared ovoid shaped at maturity (Figure 1B).

Molecular Analysis

The ITS sequences showed best match to *G. argillacea* AF033389 (type strain) and to 2 canine isolates, EU862337 and EU862335, with similarity to the type strain ranging from 97.9% to 98.5%. The ITS sequence of the isolate from case 7 differed in having an insertion of 31 base pairs that lowered the similarity to

AF033389 to 93% as calculated with use of the Blast program. Besides this insertion, the sequence showed high similarity to the reference strains of *G. argillacea*. In the phylogenetic analysis, all clinical isolates grouped with reference strains of *G. argillacea* with high bootstrap support (Figure 2). Four clinical isolates (cases 1, 2, 5, and 6) had identical ITS sequences, as was evident from their clustering in the tree. In general, intraspecies similarities among the clinical isolates was in agreement with published values for clinical and reference isolates of the species [9–11].

Patients

Clinical histories are provided for 7 patients and summarized in Table 1.

Case 1. A 10-year-old boy with X-linked CGD diagnosed at 2 months of age had a medical history of pneumonia, lymphadenitis, and osteomyelitis of the left arm. At age 8, he received a diagnosis of right middle lobe pneumonia (*Acremonium* sp), which partially responded to caspofungin. Recurrence of symptoms during antifungal treatment led to a repeat fineneedle biopsy; culture of the specimen grew *G. argillacea* on the basis of the morphology, which was confirmed by genomic sequencing (University of Texas, San Antonio). Susceptibility

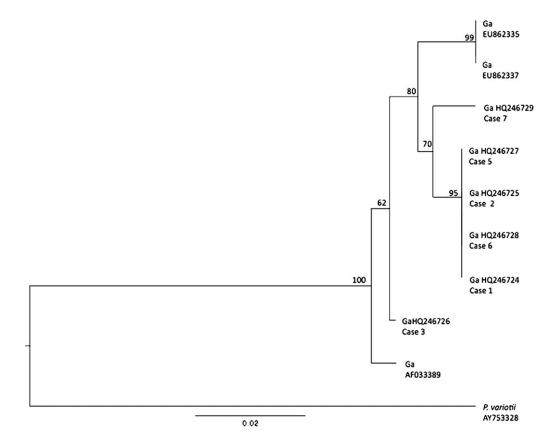

Figure 2. Phylogenetic tree of ITS sequences from 6 clinical cases and 3 reference strains (including the type strain) of *Geosmithia argillacea* and the type strain of *Paecilomyces variotii*. Genbank accession numbers are shown for both reference and case isolates (H0246724, case 1; H0246725, case 2; H0246726, case 3; H0246727, case 5; H0246728, case 6; H0246729, case 7). The numbers at the nodes indicate bootstrap values. Ga, *G. argillacea*.

Case	Diagnosis	Age/sex	Source	Sample date	Surgery	Antifungal therapy	MIC, μg/mL	lsolate Genbank access no.	Patient status
1	CGD, gp91phox	10/male	Lung, chest wall abscess	2009, 2010	Chest wall drainage, lung resection	Posaconazole, voriconazole, caspofungin	Amphotericin B, 4; itraconazole, NT; voriconazole, >16; posaconazole, 2; caspofungin, 0.5; micafungin, ≤0.015	HQ246724	Alive
2	CGD, gp91phox	25/male	Lymph node, BAL, tracheal aspirate, chest wall abscess	2005, 2007	Chest wall drainage, gene therapy	Voriconazole, caspofungin	Amphotericin B, 2; itraconazole, NT; voriconazole, >8; posaconazole, 0.5; Caspofungin, ≤0.03; micafungin, NT	HQ246725	Deceased
3	CGD, <i>P</i> 22phox	18/male	Sputum (twice)	2010	None	Posaconazole, micafungin	Amphotericin B, 4; itraconazole, >16; voriconazole, NT; posaconazole, 4; caspofungin, 0.5; micafungin, ≤0.015	HQ246726	Alive
4	CGD, <i>P</i> 47phox	40/female	BAL, endotracheal aspirate, brain abscess, lung biopsy	2000, 2005	Craniotomies, lung resection	Itraconazole amphotericin B, posaconazole	Amphotericin B, 2; itraconazole, 1; voriconazole, NT; posaconazole, NT; caspofungin, NT; micafungin, NT		Alive
5	CGD, gp91phox	24/male	Lung biopsies	2001, 2003	Lung resection	ltraconazole, posaconazole	Amphotericin B, 8; itraconazole, 4; voriconazole, >8; posaconazole, 4; caspofungin, NT; micafungin, NT	HQ246727	Alive
6	CGD, gp91phox	18/male	Lung biopsy	2006	None	Posaconazole	NT	HQ246728	Deceased

NOTE. BAL, bronchoalveolar lavage; CGD, chronic granulomatous disease; MIC, mean inhibitory concentration; NT, not tested.

testing revealed resistance to voriconazole (mean inhibitory concentration [MIC], >16 µg/mL). The MICs for caspofungin, posaconazole, and amphotericin B were 0.5, 2, and 4 µg/mL, respectively, and antifungal therapy was switched to posaconazole and caspofungin. Voriconazole was subsequently added. Despite intense oral and intravenous antifungal therapy with therapeutic levels of both azoles for 8 months, the infection progressed to involve an adjacent rib and the chest wall (Figure 3Ai). The chest wall abscess was drained; calcofluor white stain revealed true septate hyphae (Figure 3B), and the cultures grew G. argillacea. Regular twice-weekly white cell transfusions were added. After almost 2 years of intense medical therapy, failure to control the infection led to a surgical resection of his right middle lobe. At 2 months postoperative follow-up, there was no evidence of disease progression in his lung and the rib osteomyelitis seems less intense.

Case 2. A 25-year-old white man had X-linked CGD that was diagnosed in infancy. He had a history of recurrent infections and abscesses treated medically and surgically. At age 25, after 3 years without infection, he developed a case of left lower lobe pneumonia; culture of a specimen grew Phoma species. Treatment with voriconazole and caspofungin resulted in improvement of the lung lesion. A year later, during continued caspofungin and voriconazole therapy, a left upper lobe infiltrate appeared that rapidly extended into the pleural cavity and adjacent chest wall (Figure 3Aii). A sample from surgical drainage of the purulent material grew a mold identified as P. variotii. Culture of samples from repeated lung biopsies, as well as biopsy of the mass and adjacent lymph node, again grew P. variotii. ITS sequencing revealed this to be G. argillacea. Failure to control the infection despite the prolonged intensive medical therapy led to an attempt at ex vivo retroviral-mediated

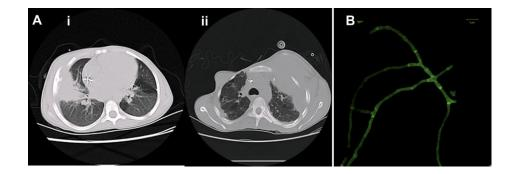

Figure 3. A, Chest computed tomographic scans demonstrating (i) a large right upper and middle lobe consolidation adjacent to the pleural surface with associated pleural reaction and rib destruction in case 1 and (ii) a left pleural and chest wall mass extending into the anterior chest wall displacing the chest wall muscles in case 2; there is destruction of the left first rib and obvious asymmetry in the anterior chest wall. B, Calcofluor white stain of chest wall abscess drainage from case 1 revealing true septate hyphae, culture of which grew *Geosmithia argillacea*.

gene therapy with a myeloreductive conditioning. The patient died almost 6 months after his gene therapy despite ongoing intensive antifungal therapy and granulocyte transfusions.

Case 3. An 18-year-old man with P22phox-deficient autosomal recessive CGD had lung infections in childhood and, from age 14, inflammatory bowel disease complicated by rectal stricture resulting in subacute obstruction not controlled by oral prednisone therapy and repeated manual anal dilations. Adalimumab, a tumor necrosis factor– α inhibitor, was added to control his inflammatory bowel disease. He developed diffuse mulch pneumonitis after exposure to aerosolized mold in a horticultural class [12]. Bronchoscopic biopsy and induced sputum samples grew several organisms, including *Actinomadura* species, *Aspergillus fumigatus*, and *G. argillacea*. The *G. argillacea* was susceptible in vitro to posaconazole. After 3 months of intense antifungal (posaconazole and micafungin) and antibacterial therapy and moderate-dose prednisone (<0.5mg/kg) therapy, the disseminated pulmonary nodules on computed tomography (CT) remained stable.

Case 4. A 40-year-old white woman with P47phox-deficient autosomal recessive CGD was relatively healthy until age 30, when she received a diagnosis of left lower lobe pneumonia and, a few months later, an *A. fumigatus* abscess in the left psoas. Shortly thereafter, she developed brain lesions, and her antifungal therapy was changed from itraconazole to amphotericin B, with the addition of voriconazole when she developed severe pneumonia. A bronchoscopy-obtained isolate was identified morphologically as *G. argillacea* by L. Sigler, MD, at the University of Alberta Microfungus Collection and Herbarium (UAMH), Devonian Botanical Garden, Edmonton, Alberta,

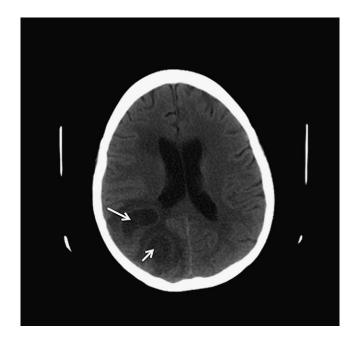

Figure 4. Computed tomographic scan showing right parietal and occipital abscesses (arrows) in case 4.

Canada [13]. Therapy was changed to liposomal amphotericin B and oral voriconazole. However, a new pulmonary infiltrate developed, and isolates from the repeat bronchoscopy and a biopsy specimen from the brain lesion were referred to UAMH for morphological confirmation [13]. Molecular sequencing performed during the present study confirmed that these isolates matched *G. argillacea*. Multiple craniotomies were required to remove all cerebral lesions (Figure 4). The intracranial infection has not recurred.

Case 5. A 25-year-old black man with X-linked CGD had left eye enucleation for candidiasis in childhood, subcorneal pustular dermatosis, and recurrent cases of pneumonia. Pulmonary infiltrates in the left lower lobe were biopsied in 2001 and resected in 2003 but recurred 3 years later in the same area. Bronchoscopy and biopsies of the lung yielded isolates for each pulmonary event that grew a mold that was then morphologically identified as *P. variotii* but confirmed here by means of sequencing as *G. argillacea*. Posaconazole prophylaxis since 2006 has controlled his lung disease.

Case 6. An 18-year-old white man with X-linked CGD received a diagnosis at 2 years of age of recurrent bronchitis and skin abscesses. He had multiple infections, including *Burkolderia multivorans* infection and fungal pneumonia, hepatic abscesses, and severe inflammatory bowel disease associated with rectovesical fistula. Culture of a biopsy of a lung lesion at age 16 grew a mold initially identified as *P. variotii* but shown here to be *G. argillacea*. The patient was treated with posaconazole, but he died of uncontrolled inflammatory bowel disease and its complications. Culture of speciments obtained premortem and at autopsy grew *Acinetobacter baumannii* and *Pseudomonas aeruginosa*, but there was no growth of fungus despite septate hyphae observed with gomori-methenamine silver stain.

Case 7. A 25-year-old man with X-linked CGD was relatively healthy until he developed pneumonia. Biopsy of the pulmonary lesion yielded isolates identified as *P. variotii*, and he initially responded to posaconazole therapy. A year after cessation of treatment, he developed severe headaches. CT of his head revealed ring enhancing lesions that were thought likely fungal. A repeated culture of the persistent lung infiltrate yielded an isolate identified as *P. variotii*, which was subsequently reidentified as *G. argillacea*. Posaconazole therapy was reinstituted, but he died 6 months later.

DISCUSSION

The genus *Geosmithia* contains numerous species formerly classified as *Penicillium*. *G. argillacea* was described in 1969 as a new thermotolerant *Penicillium* species [14]. In 1979, Pitt created the genus *Geosmithia* to distinguish isolates previously known as *Penicillium* species but that (1) formed conidia borne as cylinders from cylindrical, rough-walled phialides lacking

narrow necks, as in *Penicillium* and *Paecilomyces*, and (2) produced conidia that were not typically green [15]. The teleomorph of *G. argillacea, Talaromyces eburneus*, was first described in 1994 by Yaguchi et al [16, 17], who isolated it from soil samples in Taiwan.

The inability of CGD patients to generate microbicidal reactive oxidants predisposes them to infections due to filamentous fungi, such as Aspergillus, that are major causes of morbidity and mortality [1, 18]. To our knowledge, this is the first report of invasive mycosis due to G. argillacea in humans, all of whom had CGD. Six of our 7 CGD patients from whom G. argillacea was isolated suffered severe, protracted infection, which extended across tissue planes from lungs to adjacent ribs in 2 patients (Figure 3A) and involved dissemination to the brain in 1 patient (Figure 4), despite antifungal therapy (Figure 3A) (Table 1). Surgical resection was required in 5 patients. This aggressive disease pattern and refractoriness to medical therapy from G. argillacea resembles the courses seen with several other rare invasive filamentous molds in CGD patients, including A. nidulans, Aspergillus viridinutans, N. udagawae, and Chrysosporium zonatum that tend to disseminate and invade adjacent bone [5, 18–21].

Retrospective identification of G. argillacea for isolates dating back to 2000 that were previously identified as P. variotii highlights the morphological similarities between these 2 organisms. Features helpful for presumptive identification of G. argillacea include restricted growth at lower temperature (<28°C); beige-buff-colored colonies; rough texture of stipes (conidiophores), metulae, and phialides; and characteristic cylindrical or box-shaped conidia (Figure 1). The distinctive roughness of the fruiting structure, along with the cylindrical shape of the conidia, which is more evident in early stages of conidial growth, provides a valuable initial clue for suspicion of G. argillacea. At later stages of maturity, the conidia adopt an ovoid shape, which resembles those of P. variotii (Figure 1). The species is differentiated from Paecilomyces lilacinus, which also displays rough stipes, by lack of a mauve color on PDA and from Paecilomyces crustaceus (teleomorph Thermoascus crustaceus), which also produces cylindrical conidia and is thermotolerant, by the lack of production of a teleomorph (ascomata) in culture. It is differentiated from Merimbla ingelheimense (teleomorph Hamigera avellanea) by its rough stipes and metulae, its cylindrical phialides and conidia, and the lack of any reverse reddish brown pigments or a teleomorph in culture. The T. eburneus teleomorph of G. argillaceae is heterothallic and fails to form in culture without mating to appropriate additional strains.

Because our results indicate that all stored *P. variotii* isolates from CGD patients from sterile sites or recurrent isolations since

2000 are *G. argillacea*, this raises the possibility that some of the *Paecilomyces* infection in CGD patients in previously published reports may have been caused by *G. argillacea* [22–24]. Furthermore, similar misidentification may also occur with isolates from non-CGD patients [9]. We have molecular confirmation of *G. argillacea* from formally identified *P. variotii* isolates from 3 non-CGD patients (unpublished data), all of whom had underlying immune suppression. A large-scale, complete genomic sequencing of all *P. variotii* clinical isolates would be important for gaining an understanding of species-specific pathogenicity in different population groups, as well as their susceptibility profiles.

ITS sequencing to compare sequences with those of reference strains provided a definitive method for identification of the isolates as G. argillacea (high similarity, typically >97%; Figure 2) and unambiguous differentiation from P. variotii (low similarity, <77%; Figure 2) and from other morphologically similar organisms, such as P. crustaceus, P. lilacinus, and *M. ingelheimense* (not shown, low similarity, usually in the range 59%-84%). Phylogenetic analysis of the ITS sequences showed clustering of our clinical isolates with 3 reference strains of G. argillacea, which was supported by high bootstrap values in the phylogenetic tree. ITS sequencing was recently shown to have sufficient interspecific variation for identification of G. argillacea and differentiation from morphologically related species [9]. It is interesting to note the presence of an insertion sequence of 31 base pairs in the ITS sequence of the isolate from case 7. Such insertion sequences, which highlight the intraspecies ITS sequence heterogeneity, have been described in other molds [25, 26] but not in G. argillacea.

Apart from the previous presentation of case 4 [13], to our knowledge, there has been no detailed report on G. argillacea as a human pathogen. Thus far, its only association with mammalian disease has been a single case of systemic mycosis in a German shepherd dog with extensive granuloma formation [11]. Very recently, Houbraken et al used genomic sequencing to identify 4 strains of T. eburneus (teleomorph of G. argillacea) among 34 isolates morphologically identified as Paecilomyces species [9]. These isolates were obtained from blood cultures during a pseudo-outbreak in a hospital, from a cystic fibrosis patient, and from the peritoneal dialysis fluid and blood of a patient; however, no clinical information associated with those isolates was provided [9]. Two recent publications report the isolation of G. argillacea among many other pathogens in sputum and bronchoalveolar lavage aspirates from patients with cystic fibrosis [10, 27]. Despite chronic colonization in these patients, there was no clinical correlation of pulmonary deterioration with G. argillacea isolation, nor did the fungus present a clinical problem even in patients undergoing lung transplantation, thus suggesting that G. argillacea is not a pathogen in cystic fibrosis.

The *G. argillacea* isolates from most of the patients in this report, as well as those described in the reports of patients with cystic fibrosis, exhibited broad resistance to most oral antifungals, such as itraconazole, voriconazole, and in some, posaconazole (Table 1). In vitro susceptibility was limited to echinocandins, such as micafungin or caspofungin. However, the results of in vitro susceptibility testing of molds may not correspond with clinical outcomes, as was the case in these patients, and breakpoints with proven relevance have yet to be identified or approved by CLSI or any other regulatory agency. Additional studies are needed to correlate clinical outcome with susceptibility data. However, surgery helped achieve local control or cure in several patients.

We conclude that obtaining diagnostic tissue samples from CGD patients to correctly identify pathogens is essential. *G. argillacea* is a previously underappreciated and frequently misdiagnosed pathogen in CGD. When *P. variotii* is identified phenotypically, molecular approaches should be used to exclude *G. argillacea*, because the aggressive pattern of *G. argillacea* infection to invade across tissue planes and disseminate, as well as its refractoriness to medical treatment, warrants intensive appropriate antifungal therapy and consideration of early surgery for resectable lesions.

Acknowledgements

Financial support. This work was supported by the National Institutes of Allergy and Infectious Diseases Division of Intramural Research and the Clinical Center of the National Institutes of Health. L. Sigler receives grant support from the Natural Sciences and Engineering Research Council of Canada (NSERC).

Potential conflicts of interest. All authors: no conflicts.

References

- Segal BH, Leto TL, Gallin JI, Malech HL, Holland SM. Genetic, biochemical, and clinical features of chronic granulomatous disease. Medicine (Baltimore) 2000; 79:170–200.
- Holland SM. Chronic granulomatous disease. Clin Rev Allergy Immunol 2010; 38:3–10.
- Greenberg DE, Shoffner AR, Zelazny AM, et al. Recurrent *Granulibacter bethesdensis* infections and chronic granulomatous disease. Emerg Infect Dis 2010; 16:1341–8.
- 4. Sugui JA, Vinh DC, Nardone G, et al. *Neosartorya udagawae (Aspergillus udagawae)*, an emerging agent of aspergillosis: how different is it from *Aspergillus fumigatus*? J Clin Microbiol **2010**; 48:220–8.
- Vinh DC, Shea YR, Sugui JA, et al. Invasive aspergillosis due to Neosartorya udagawae. Clin Infect Dis 2009; 49:102–11.
- White T, Burns T, Lee S, Taylor J. Amplification and direct sequencing of fungal ribosomal RNA genes for phylogenetics. In: Gelfand DH, Innis MA, Sninsky JJ, White TJ, eds: PCR protocols: a guide to methods and applications. San Diego, CA: Academic Press, 1990; 315–322.
- Felsenstein J. Comparative methods with sampling error and withinspecies variation: contrasts revisited and revised. Am Nat 2008; 171:713–25.
- Clinical and Laboratory Standards Institute. Reference method for broth dilution antifungal susceptibility testing of filamentous fungi; approved standard, 2nd ed. CLSI document M38-A2, Wayne, PA: Clinical and Laboratory Standards Institute, 2008.

- Houbraken J, Varga J, Rico-Munoz E, Johnson S, Samson RA. Identification of *Paecilomyces variotii* in clinical samples and settings. J Clin Microbiol 2010; 48:2754–61.
- Giraud S, Pihet M, Razafimandimby B, et al. *Geosmithia argillacea*: an emerging pathogen in patients with cystic fibrosis. J Clin Microbiol 2010; 48:2381–6.
- Grant DC, Sutton DA, Sandberg CA, et al. Disseminated *Geosmithia argillacea* infection in a German shepherd dog. Med Mycol 2009; 47:221–6.
- Siddiqui S, Anderson VL, Hilligoss DM, et al. Fulminant mulch pneumonitis: an emergency presentation of chronic granulomatous disease. Clin Infect Dis 2007; 45:673–81.
- Sigler L, Summerbell RC, Walsh TJ, Sarabia A, Anderson VL, Holland SM. *Penicillium (Geosmithia) argillaceum* causing pulmonary and cerebral infection in a patient with chronic granulomatous disease. Poster presentation at American Society of Microbiology annual meeting. 2001. ASM F-138. Orlando, FL, May 22, 2001.
- Stolk AC. Penicillium argillaceum sp. nov., a thermotolerant Penicillium. Trans Br Mycol Soc 1969; 53:307–11.
- Pitt J. Geosmithia gen nov for Penicillium lavendulum and related species. Can J Bot 1979; 57:2021–30.
- Yaguchi T, Someya A, Nishimura K. Two new species of *Talaromyces* from Taiwan and Japan. Mycoscience **1994**; 35:249–55.
- Yaguchi T, Udagawa S, Nishimura K. *Geosmithia argillacea* is the anamorph of *Talaromyces eburneus* as a heat resistant fungus. Crypt Mycol 2005; 26:133–41.
- Gallin JI, Zarember K. Lessons about the pathogenesis and management of aspergillosis from studies in chronic granulomatous disease. Trans Am Clin Climatol Assoc 2007; 118:175–85.
- Segal BH, DeCarlo ES, Kwon-Chung KJ, Malech HL, Gallin JI, Holland SM. Aspergillus nidulans infection in chronic granulomatous disease. Medicine (Baltimore) 1998; 77:345–54.

- Dotis J, Roilides E. Osteomyelitis due to Aspergillus spp. in patients with chronic granulomatous disease: comparison of Aspergillus nidulans and Aspergillus fumigatus. Int J Infect Dis 2004; 8:103-10.
- Roilides E, Sigler L, Bibashi E, Katsifa H, Flaris N, Panteliadis C. Disseminated infection due to *Chrysosporium zonatum* in a patient with chronic granulomatous disease and review of non-*Aspergillus* fungal infections in patients with this disease. J Clin Microbiol **1999**; 37:18–25.
- 22. Wang SM, Shieh CC, Liu CC. Successful treatment of *Paecilomyces variotii* splenic abscesses: a rare complication in a previously unrecognized chronic granulomatous disease child. Diagn Microbiol Infect Dis **2005**; 53:149–52.
- Williamson PR, Kwon-Chung KJ, Gallin JI. Successful treatment of *Paecilomyces varioti* infection in a patient with chronic granulomatous disease and a review of *Paecilomyces* species infections. Clin Infect Dis 1992; 14:1023–6.
- Cohen-Abbo A, Edwards KM. Multifocal osteomyelitis caused by *Paecilomyces varioti* in a patient with chronic granulomatous disease. Infection 1995; 23:55–7.
- Bagyalakshmi R, Therese KL, Madhavan HN. Nucleotide polymorphisms associated with internal transcribed spacer (ITS) regions of ocular isolates of *Aspergillus flavus*. J Microbiol Methods 2007; 68:1–10.
- Woo PC, Leung SY, To KK, et al. Internal transcribed spacer region sequence heterogeneity in *Rhizopus microsporus*: implications for molecular diagnosis in clinical microbiology laboratories. J Clin Microbiol 2010; 48:208–14.
- 27. Barton RC, Borman AM, Johnson EM, et al. Isolation of the fungus *Geosmithia argillacea* in sputum of people with cystic fibrosis. J Clin Microbiol **2010**; 48:2615–7.